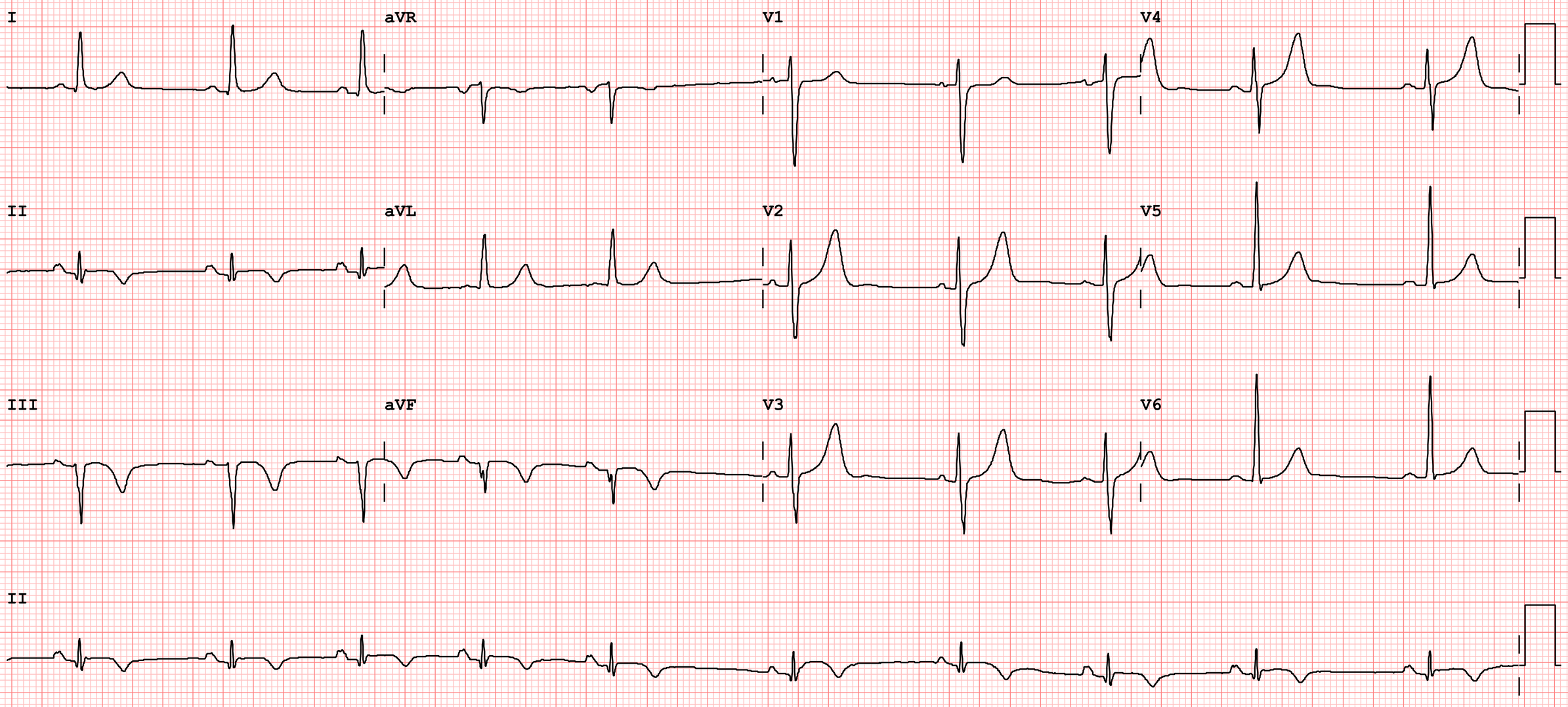
KAMPA RAJKUMAR 11/09/2020 11:14:45

37 Years Male SRINIVASA HEART CENTRE,HNK,WGL.

Rate	62	. SINUS RHYTHM	normal P axis, V-rate 50- 99
RR	968	. INFERIOR INFARCT, RECENT	Q>35mS, ST>0.07mV, T neg, II-aVF
PR	139	. MINIMAL ST ELEVATION, ANTERIOR LEADS	ST >0.10mV, V1-V4
QRSD	91		
QT	426		
QTcB	433		
QTcF	431		
--AXIS--			
P	45		
QRS	-26		
T	-46		

- ABNORMAL ECG -

12 Lead; Standard Placement Unconfirmed Diagnosis



Device: Speed: 25 mm/sec Limb: 10 mm/mV Chest: 10.0 mm/mV F 60~ 0.15-150 Hz 100B CL P?